

CASE REPORT

GALACTOSIALIDOSIS IN A NEWBORN WITH A NOVEL MUTATION IN THE *CTSA* GENE PRESENTING WITH TRANSIENT HYPERPARATHYROIDISMOkulu E^{1,*}, Tunc G¹, Eminoglu T², Erdeve O¹, Atasay B¹, Arsan S¹

***Corresponding Authors:** Emel Okulu, M.D., Department of Pediatrics, Division of Neonatology, Ankara University School of Medicine, Tip Fakultesi Street, 06620 Mamak, Ankara, Turkey. Tel: +90-312-595-6599. Fax: +90-312-319-1440. E-mail: emelokulu@gmail.com

ABSTRACT

Galactosialidosis is a lysosomal storage disease caused by deficiency of protective protein that is encoded by the cathepsin A (*CTSA*) gene localized on chromosome 20q13.1. Mutations of this gene are the cause of galactosialidosis that result in loss of function of protective protein. Galactosialidosis is an autosomal recessive inherited disease and has been divided into three subtypes based on age of onset and the severity of clinical manifestations. We report an early infantile form of galactosialidosis in a newborn with a novel mutation on the *CTSA* gene.

Keywords: Galactosialidosis; Hyperparathyroidism; Newborn

INTRODUCTION

Galactosialidosis is a lysosomal storage disease caused by deficiency of protective protein/cathepsin A (PPCA). This protein forms a complex with β -galactosidase and α -neuraminidase, and has a distinct protective and catalytic function. Protective protein/cathepsin A is encoded on chromosome 20, and mutations of this gene have been reported. Galactosialidosis is an autosomal recessive inherited disease and has been divided into three subtypes based on age of onset and the severity of clinical manifestations. All three forms of the disease are considered rare, and the most severe form is the early infantile form [1-4]. We herein report a new novel homozygous mutation for

the cathepsin A (*CTSA*) gene in a Turkish newborn with galactosialidosis and transient hyperparathyroidism.

Case Report. The female newborn was born at term, by cesarean section because of fetal bradycardia, as the first child of healthy consanguineous parents, with a birth weight of 3050 g (50 percentile) a length of 50 cm (50-75 percentile) and a head circumference of 36 cm (90 percentile). Their first pregnancy had ended in abortion, and the second was terminated with *in utero exitus* at 26 weeks' gestation when cardiomegaly and polyhydramnios had been detected.

The infant was admitted to the neonatal intensive care unit at another center with respiratory insufficiency on the first day of life. She had convulsions and was referred to our hospital on the fifth day of her life. Physical examination on admission showed a coarse face, hepatosplenomegaly, hypotonia, increased deep tendon reflexes of lower extremities (Figure 1). Laboratory tests revealed anemia [hemoglobin (Hb) 9.0 g/dL], neutropenia [white blood cell (WBC) count 3.920/mm³], hypocalcemia (6.9 mg/dL; reference range 8.7-10.4 mg/dL), hypophosphatemia (3.48 mg/dL; reference range 4.5-6.5 mg/dL) and elevated alkaline phosphatase (ALP) levels (747.0 U/L; reference range 122.0-473.0 U/L). On further investigation, serum parathormone (PTH) was markedly elevated (676.2 pg/L; reference range 11.0-67.0 pg/L) whereas serum 25-hydroxyvitamin D [25(OH)D] was normal (31.0 ng/mL; reference range 20.0-60.0 ng/mL). Vitamin D₃ (1000.0 U ergocalciferol/day) and calcium (150.0 mg/kg/d) therapies were initiated orally. Although serum calcium and phosphate reached normal levels on following days, the alkaline phosphatase (ALP) level slightly increased (854.0 U/L), PTH remained high (but decreased) (301.0 pg/mL) and serum 25(OH)D was normal (23.3 ng/mL). Abdominal

¹ Department of Pediatrics, Division of Neonatology, Ankara University School of Medicine, Ankara, Turkey

² Department of Pediatrics, Division of Pediatric Metabolism, Ankara University School of Medicine, Ankara, Turkey



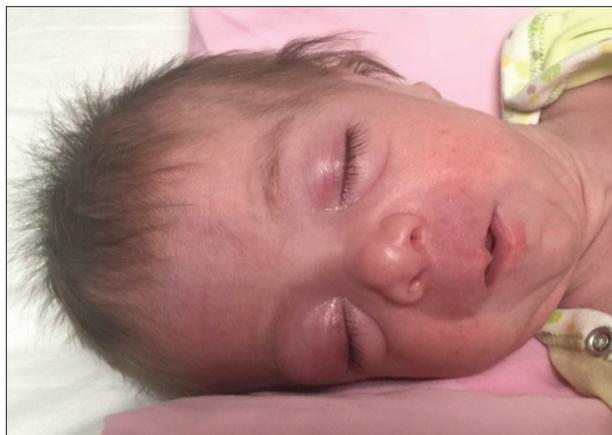

Figure 1. Coarse face of the patient.

ultrasonography demonstrated splenomegaly. An echocardiogram detected ventricular septal defect and pulmonary stenosis. Ophthalmological evaluation revealed albinoid appearance on the maculae.

Clinical and laboratory findings suggested the lysosomal storage disease. The β -galactosidase activity was as low as 5.62 nmol/h/mL (normal range 85.4 ± 22.7). The activities of other lysosomal enzymes were normal. No mutation on the *GLB1* gene was detected. A homozygous mutation on the *CTSA* gene, p.F191Pfs*39 (c.569_570 delTT) was identified by genetic analysis. Secondary hyperparathyroidism in the infant was resolved biochemically at 5 months of age, but she suffered recurrent aspiration pneumonias and died at 8 months of age. An informed consent was obtained from the family.

DISCUSSION

Galactosialidosis is an autosomal recessive transmitted lysosomal storage disease due to a defect of the protective protein. The protective protein forms a complex with β -galactosidase and α -neuraminidase, and protects these enzymes against excessive proteolytic degradation. Several mutations of the gene encoding this protein have been reported [1-4]. We herein present a newborn infant case with galactosialidosis and transient hyperparathyroidism due to a novel mutation.

There are three phenotypic types of galactosialidosis that are characterized by the age of onset and clinical symptoms. Early infantile onset is characterized by hydrops fetalis, oedema, organomegaly, coarse facial features, cardiomyopathy, ocular abnormalities, skeletal dysplasia, mental retardation and early death. The late infantile form presents with organomegaly, cardiac involvement and skeletal dysplasia without neurological symp-

toms. The juvenile/adult form is mainly characterized by neurological signs, skin involvement and long survival. The early infantile form is the most severe form, which may also appear as non immune hydrops fetalis. Specific therapy for galactosialidosis is not available at present [1,5,6]. Our case was the early infantile form presenting with coarse face, organomegaly, seizure, cardiac and ocular abnormalities, and her parents had consanguinity with a history of an *in utero exitus* with hydrops fetalis at 26 weeks' gestation.

The *CTSA* gene encoding the protective protein has been localized on chromosome 20q13.1. Mutations of this gene are the cause of galactosialidosis resulting in the loss of function of protective protein [1,3,7]. A novel homozygous *CTSA* gene mutation at p.F191Pfs*39 (c.569_570 delTT) that gave rise to a frameshift and premature termination codon was defined in our patient.

Primary and secondary hyperparathyroidism are both rare disorders in the neonatal period. Previous reports of neonates and infants with mucopolidosis type II and sialidosis type II have described radiological and biochemical abnormalities compatible with hyperparathyroidism [8-10]. It has been suggested that hyperparathyroidism in these patients can be related to impaired transplacental calcium transport or tissue hypersensitivity to circulating PTH [9-12]. However, the case presented here is the first patient with galactosialidosis exhibiting transient neonatal hyperparathyroidism. The patient had increased serum PTH and ALP activity, decreased serum phosphorus and calcium, but normal 25(OH)D levels. Secondary hyperparathyroidism persisted in contrast to oral supplemental support up to 5 months of age.

We conclude that galactosialidosis is similar to mucopolysaccharidosis type IV, sialidosis, mucopolidosis type 2, GM1 gangliosidosis should be kept in mind in the presence of coarse facial features in a newborn with organomegaly and hyperparathyroidism. To define the relation on novel mutations and new manifestations, more genetic and clinical investigations of the disease are needed.

ACKNOWLEDGMENTS

We thank Serdar Ceylaner, Associate Professor at the InterGen Genetic Disease Center, Ankara, Turkey, for the genetic analysis of the patient.

Declaration of Interest. The authors report no conflicts of interest. The authors alone are responsible for the content and writing of this article.

REFERENCES

1. D'Azzo A, Andria G, Strisciuglia P, Galjaard H. Galactosialidosis. In: Scriver CM, Beaudet AL, Sly WS, Valle D, Eds. *The Metabolic and Molecular Bases of Inherited Disease*, 8th ed. 8th ed. New York, NY, USA: McGraw-Hill. 2001: 3811-3826.
2. Zammarchi E, Donati MA, Morrone A, Donzelli GP, Zhou XY, D'Azzo A. Early-infantile galactosialidosis: Clinical biochemical and molecular observations in a new patient. *Am J Med Genet*. 1996; 64(3): 453-458.
3. Shimmoto M, Fukuhara Y, Itoh K, Oshima A, Sakuraba H, Suzuki Y. Protective protein gene mutations in galactosialidosis. *J Clin Invest*. 1993; 91(6): 2393-2398.
4. Patel MS, Callahan JW, Zhang S, Chan AK, Unger S, Levin AV, *et al*. Early-infantile galactosialidosis: Prenatal presentation and postnatal follow-up. *Am J Med Genet*. 1999; 85(1): 38-47.
5. Prada CE, Gonzaga-Jauregui C, Tannenbaum R, Penney S, Lupski JR, Hopkin RJ, *et al*. Clinical utility of whole-exome sequencing in rare diseases: Galactosialidosis. *Eur J Med Genet*. 2014; 57(7): 339-344.
6. Lehman A, Mattman A, Sin D, Pare P, Zong Z, D'Azzo A, *et al*. Emphysema in an adult with galactosialidosis linked to a defect in primary elastic fiber assembly. *Mol Genet Metab*. 2012; 106(1): 99-103.
7. Shimmoto M, Takano T, Fukuhara Y, Oshima A, Sakuraba H, Suzuki Y. Japanese-type adult galactosialidosis: A unique and common splice junction mutation causing exon skipping in the protective protein/carboxypeptidase gene. *Proc Jpn Acad*. 1990; 66(B): 217-222.
8. Turker G, Hatun S, Gulleroglu K, Cimenoglu F, Gokalp AS, Coskun T. Rickets-like radiological and biochemical features of neonatal mucopolidosis II (I-cell disease): Report of two cases. *Turk J Pediatr*. 2005; 47(4): 37-38.
9. Sathasivam A, Garibaldi L, Murphy R, Ibrahim J. Transient neonatal hyperparathyroidism: A presenting feature of mucopolidosis type II. *J Ped Endocrinol Metab*. 2006; 19(6): 859-862.
10. Eminoglu TF, Ozkan M, Igdoura S, Dursun A, Zenciroglu A. Transient neonatal hyperparathyroidism: A presenting feature of sialidosis type II. *J Pediatr Endocrinol Metab*. 2013; 26(7-8): 767-769.
11. David-Vizcarra G, Briody J, Ault J, Fietz M, Fletcher J, Savarirayan R, *et al*. The natural history and osteodystrophy of mucopolidosis types II and III. *J Paediatr Child Health*. 2010; 46(6): 16-22.
12. Lin MH, Pitukcheewanont P. Mucopolidosis type II (I-cell disease) masquerading as rickets: Two case reports and review of literature. *J Pediatr Endocrinol Metab*. 2012; 25(1-2): 191-195.