

Short Communication / Kısa Bilimsel Çalışma

Spirocercosis in a dog

M. Ziyet YILDIRIM¹, Osman KUTSAL¹, Hamza AVCIOĞLU²

¹ Department of Pathology, Faculty of Veterinary Medicine, Ankara University, Ankara, ²Department of Parasitology, Faculty of Veterinary Medicine, University of Atatürk, Erzurum.

Summary: Pathological findings in spirocercosis encountered in a female, 7 months old, mongrel dog which was found dead in a heavily forested area and brought to the Pathology Department of Veterinary Medicine Faculty of Ankara University to be necropsied with toxication suspicion by the Directorship Branch Office of Nature Protection and National Parks of Ankara Province are described. At necropsy, 23 independent, 0.8-1 cm diametered nodules which were hard in consistency and showed ash-gray whitish color and had red string-like material in the center of the cut surface that were diffusely located on mesenterium mainly close to curvatura major of the stomach are observed. At jejunum, under serosa another nodule with the same characteristics is seen. Another three masses that were able to be seen even from the serosa of the stomach are encountered. At the part of aorta that is close to the apertura thoracis cranialis numerous nodules with the same characteristics are found. In histopathological examination of the nodules that were taken from aorta, mesenterium, stomach and the intestine, granulomas consisted of parasite (*Spirocerca lupi*) in the center and was surrounded by necrotic tissue and cellular infiltrations of mainly eosinophil and neutrophil leukocytes with plasma cells, macrophages and lymphocytes are observed in tunica adventitia of aorta, under serosa in the intestine and mesenterium as solid nodules. It is also observed that cellular infiltration was surrounded by connective tissue.

Key words: Dog, *Spirocerca lupi*, spirocercosis

Bir köpekte spiroserkozis olgusu

Özet: Ormanlık bir alanda ölü olarak bulunmuş ve toksikasyon şüphesi ile Ankara Valiliği, Doğa Koruma ve Milli Parklar Şube Müdürlüğü tarafından Ankara Üniversitesi Veteriner Fakültesi Patoloji Anabilim Dalı'na nekropsisi yapılmak üzere getirilen, 7 aylık, dişi sokak köpeğinde Spirocercosis olgusu patolojik bulguları ile tanımlandı. Nekropside, mezenterium üzerine yayılmış ve özellikle mezenteriumun, midenin kurvatura major'una yakın kısmında yoğunlaşmış; 0.8- 1 cm çapında, sert kıvamlı, kesit yüzü boz beyaz renkte olan ve kesitin merkezinde kırmızı renkte iplik benzeri yapılar bulunduran, birbirinden bağımsız 23 adet kitleye rastlandı. Jejunum üzerinde, seroza altında benzer özellikte bir adet kitle görüldü. Mide serozası üzerinden de seçilebilen yine 3 adet kitle dikkati çekti. Apertura thoracis cranialis'e yakın bölgede aorta üzerinde çok sayıda benzer kitlelere rastlandı. Aorta, mezenterium, mide ve bağırsaklardan alınmış kitlelerin yapılan histopatolojik incelemelerinde aorta'nın adventisya tabakasında, bağırsak serozası altında ve mezenteriumda solid nodüller şeklinde görülen kitlelerin merkezlerinde parazit (*Spirocerca lupi*)'e ait yapılar ile etrafında nekrotik doku ve çoğunluğunu nötrofil ve eozinofil lökositlerin oluşturduğu, aralarında plazma hücresi, makrofaj ve lenfositlerin de bulunduğu hücre infiltrasyonuna rastlandı. Hücre infiltrasyonunun etrafının bağ doku hücrelerince çevrelenmiş olduğu dikkati çekti.

Anahtar sözcükler: Köpek, *Spirocerca lupi*, spiroserkozis.

Spirocercosis is a parasitic disease encountered in all wild felidae and canidae mainly dogs and foxes and caused by nematoda *Spirocerca lupi* which is a member of *Thelaziidae* family (2, 5, 8, 18). It is widely distributed throughout the world and is most prevalent in tropical and subtropical countries. Caprophageus beetles (*Scabeus*) play an important role as intermediate hosts while animals such as lizards, snakes, frogs, birds, rodents and rabbits as paratenic hosts in the disease (5, 8, 18). L₁ formed embryonated eggs found in the feces of definitive hosts are taken by intermediate hosts;

caprophageus beetles and transformed into L₃ form. In definitive hosts that were fed with infected beetles or paratenic hosts which had hunted infected beetles before, larvae penetrate into the stomach wall; pass to the gastric arteries and migrate until they reach to the thoracic aorta. Parasitic larvae reaching to the aorta in 1- 2 weeks after taken to the organism, develop especially in the thoracic part of the aorta in 90 days; migrate to the esophagus wall and transform into mature parasites in cystic nodules (5, 8, 10, 17, 18). Mature male and female parasites are red colored, 30- 54 mm and 54- 80 mm in length

respectively. Cystic nodules are opened to the esophagus lumen with a fistula; eggs of the female parasites pass to the esophagus lumen with this fistula and discarded with the feces of the definitive host (2, 5). Although the prepatent period of the disease is reported as 5- 6 months (8,18) there are still questions to be answered on the life-cycle of the parasite and the pathogenesis of the disease as the disease is also encountered in 3- 4 months old dogs (11).

Clinical findings show variations with the severity and localization of the disease and may not be observed if the disease occurs in mild form. Due to the obstructions in the esophagus, anorexia, vomiting and loss in body weight may be seen. In blood analysis leucocytosis and normocytic or microcytic anemia may be observed. Increase in alkaline phosphatase (ALP), creatine kinase (CK), amylase (AMYL) and lactate dehydrogenase (LDH) levels are observed biochemical changes. Sudden death may develop if a rupture occurs during the migration of the parasite in the aorta wall (6, 7).

Macroscopical findings are mainly encountered in aorta and esophagus where the parasite migrate and settle down (1, 2, 5, 8). Ectopic localizations to the organs and tissues such as organs in the thoracic cavity, kidney, and skin with the migration of the parasite in blood circulation are also reported (2, 16). Tumor like nodules that may extend to a diameter of 4 cm are found in submucosa of the esophagus and adventitia or media of the aorta. These nodules are composed of neutrophils and macrophages around the parasite in the middle and surrounded by a thick capsule made of connective tissue (2, 6, 7, 8, 13). Fibrosarcoma, osteosarcoma and undifferentiated sarcoma cases are associated in animals with Spirocercosis. Lung, kidney, stomach, adrenal glands, regional lymph nodes, heart and lingual metastases of these tumors are encountered (2, 8, 14). Another typical lesion of the disease is spondylitis which is thought to occur due to parasite migration and cyst formation in the caudal thoracic vertebrae and can be diagnosed with radiography (2, 8, 10). Clinical diagnose can be performed from anemnesis and considering nodular formations in the esophagus with endoscopy. Definite diagnosis of the disease can be put by finding embryonated eggs in feces (8, 9, 17).

Several studies were performed on incidence, distribution and pathology of the disease in Turkey (1, 3, 4, 12, 15).

Spirocerosis cases are encountered rarely as *Spirocerca lupi* can only complete its development in caprophageous beetles. The case is reported for further studies as mature parasites are not found in the esophagus lumen; parasitic granulomas are encountered

on mesenterium as well as esophagus, stomach and aorta and as the case shows the pathogenesis of the disease step by step.

Case History

A female, 7 months old, mongrel dog which was found dead in a heavily forested area and brought to the Pathology Department of Veterinary Medicine Faculty of Ankara University to be necropsied with toxication suspicion by the Directorship Branch Office of Nature Protection and National Parks of Ankara Province is constituted the case material. After necropsy the tissues are examined macroscopically and tissue samples are fixed in 10 % neutral formaldehyde solution. Tissue samples are processed routinely, embedded in paraffin, five μ sections are prepared and stained with hematoxylin and eosin (H&E).

Parasites are collected from opened parasitic granulomas, put in lactophenol and diagnosed as *Spirocerca lupi* under light microscope (9) in Department of Parasitology, Faculty of Veterinary Medicine, Ankara University.

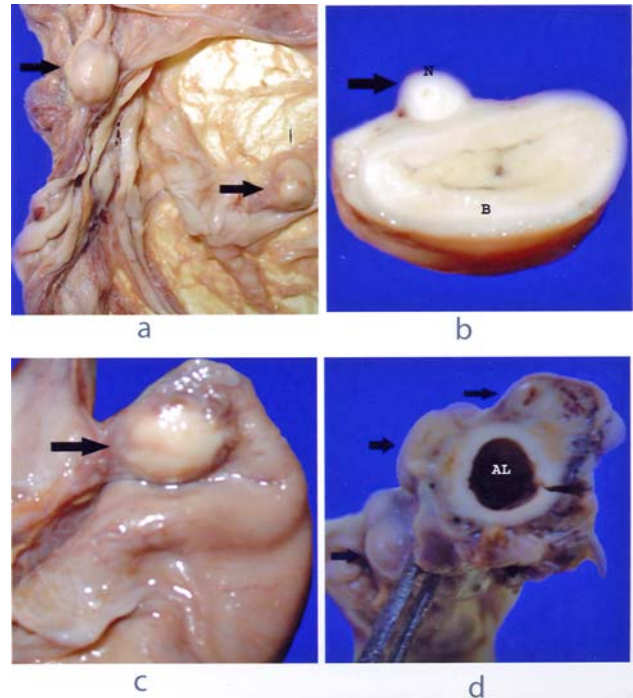

Figure 1. Parasitic granulomas (arrows) in spiocercosis
a. Mesenterium, b. Jejunum; N: Nodular formation, B: Intestine (jejunum), c. Cardia of stomach; Stomach., d. Aorta; AL: Aorta lumen.
Şekil 1. Spiroserkozis' te görülen parazitik granulomlar (oklar)
a.Mezenyeriyum, b. Jejunum; N: Nodüler yapılar, B: Bağırsak (jejunum), c. Midenin kardiyası; Mide. d. Aorta; AL: Aorta lümeni.

In macroscopical examination, hard in consistency, 23 independent, 0.8- 1 cm diametered nodules that were diffusely located on mesenterium mainly close to

curvatura major of the stomach are observed (Figure 1a). On cut surface of the nodules it is realized that red colored string like structures in the center were surrounded by a large whitish colored area. More masses with the same characteristics are found located one on jejunum under serosa (Figure 1b), three on stomach, one on esophagus where enters the stomach (Figure 1c) and numerous on aorta (Figure 1d).

Upon histopathological examinations of the masses; sections of the parasite *Spirocerca lupi* in the center of nodules in adventitia of the aorta (Figure 2a), under serosa of esophagus, stomach, intestine (Figure 2b) and mesenterium are encountered. These parasite sections were surrounded by necrotic tissue, cellular infiltrations mainly composed of eosinophil and neutrophil leucocytes, plasma cells, macrophages and lymphocytes and by fibroblasts and fibrocytes in the outer layer.

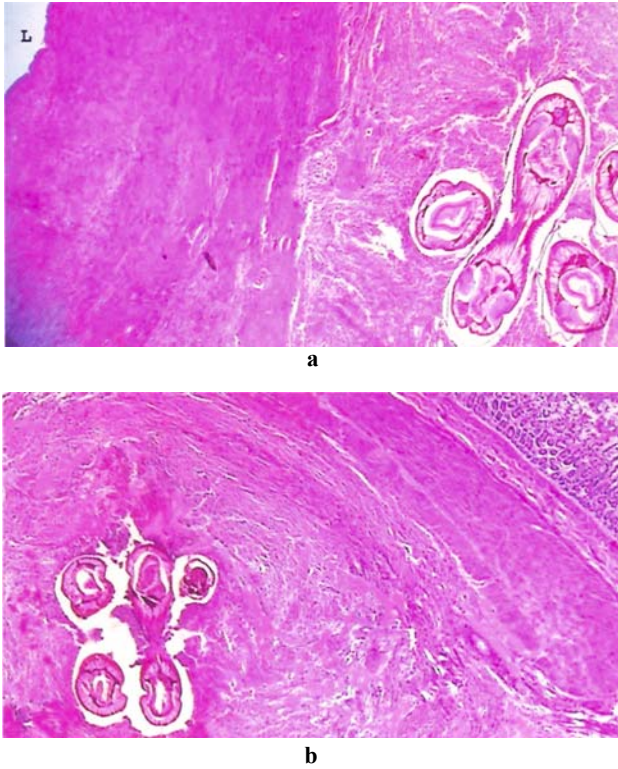

Figure 2. Microscopical appearance in spirocercosis.
a. Parasitic granuloma developed in the adventitia of Aorta; L: Lumen. x40
b. Parasitic granuloma in serosa of intestine. x40.
Şekil 2. Spiroserkozis' te mikroskopik görünüm.
a. Aorta'nın adventisya tabakasında şekillenmiş parazitik granülom; L: Lümen. x 40
b. Bağırsağın serozasında parazitik granülom. x 40.

Spirocercosis with long prepatent duration is mainly known to occur in aged dogs (8, 10) and one year old or younger dogs are considered to be in minimum risk group (10). As reported in only a few cases (6, 11), it is found interesting that the dog is 7 months old in the case.

When the pathogenesis of the disease is considered, the parasitic nodules are mainly localized on stomach, esophagus and aorta and if the nodules are encountered in other locations it is called ectopic (2, 8, 16). In this case numerous (23 unit) nodules were observed to show ectopic localization on mesenterium. We thought that the etiologic agent might have come to mesenterium through the gastric arteries.

As the case material was found dead and brought to our department with the suspicion of toxication, clinical examination of the dog could not be performed. That's why we were not able to make any comments on clinical or laboratory findings.

Mature parasites were not encountered in the lumen of esophagus and there were no lesions on the mucosa. This showed us that the disease had not completed its development yet.

References

1. Atasever A, Yazar S, Yıldırım A (2005): *Köpeklerde spirocercosis olguları*. Ankara Üniv Vet Fak Derg, **52**, 127-130.
2. Bailey WS (1972): *Spirocerca lupi: a continuing inquiry*. J. Parasitol **58**, 3-22.
3. Doğanay A (1983): *Ankara köpeklerinde görülen helmint türleri, bunların yayılışı ve halk sağlığı yönünden önemi*. Ankara Üniv Vet Fak Derg, **30**, 550-561.
4. Güralp N, Dinçer Ş, Kemer C, Cantoray R, Taşan E (1977): *Elazığ yöresi köpeklerinde görülen iç ve dış parazitler ile bunların yayılış oranları üzerinde araştırmalar*. Fırat Üniv Vet Fak Derg, **5**, 7-11.
5. Güralp N (1981): *Helmintoloji*. Ankara Üniversitesi Veteriner Fakültesi Yayınları, Ders Kitabı, Ankara Üniversitesi Basımevi, Ankara.
6. Hamir AN (1984): *Perforation of thoracic aorta in a dog associated with Spirocerca lupi infection*. Aust Vet J, **61**, 65.
7. Ivoglu B (1977): *Fatal aortic aneurysm and rupture caused by Spirocerca lupi in a dog*. JAVMA, **170**, 834.
8. Jones TC, Hunt RD, King NM (1997): *Diseases caused by parasitic helminths and arthropods*. 622-624. In: Cann C (Ed), Veterinary Pathology. Sixth Edition, Williams & Wilkins, Philadelphia.
9. Levine ND (1968): *Spirurorids*. 397-435. In: Levine ND (Ed), *Nematode Parasites of Domestic Animals and of Man*: Burgess Publishing Company, Minneapolis.
10. Mazaki-Tovi M, Baneth G, Aroch I, Harrus S, Kass PH, Ben-Ari T, Zur G, Aizenberg I, Bark H, Lavy E (2002): *Canine spirocercosis: clinical, diagnostic, pathologic, and epidemiologic characteristics*. Vet Parasitol, **107**, 235-250.
11. Melendez RD, Suarez-Pellin C (2001): *Spirocerca lupi and dogs: the role of nematodes in carcinogenesis*. Trends Parasitol, **17**, 516.
12. Özer H, Metin N, Karadaş E (1989): *Köpeklerin özefagus ve aorta'larında saptanan Spirocerca lupi nodülleri ve bu nodüllerin morfolojik özellikleri*. Fırat Üniv Derg, **3**, 69-74.

13. Pence DB, Stone JE (1978): *Visceral lesions in wild carnivores naturally infected with Spirocerca lupi*. Vet Pathol, **15**, 322-331.
14. Ranen E, Lavy E, Aizenberg A, Perl S, Harrus S (2004): *Spirocercosis-associated esophageal sarcomas in dogs. A retrospective study of 17 cases (1997-2003)*. Vet Parasitol, **119**, 209-221.
15. Taşan E (1985): *Elazığ kırsal yöresi köpeklerinde helmintlerin yayılışı ve insan sağlığı yönünden önemi*. Doğa Bilim Derg, **8**, 160-167.
16. Turk RD (1960): *Occurance of the nematode Spirocerca lupi in unusual locations*. JAVMA, **137**, 721-722.
17. URL 1-*Spirocerca lupi* in Dogs and Cats.
Erişim: <http://www.goldenvetlab.co.za/spirocerca%20lupi.htm>
Erişim tarihi: 08.02.2004
18. URL 2- *Spirocerca lupi*.
Erişim: http://cal.vet.upenn.edu/dxendopar/parasitepages/filariidsandspirurids/s_lupi.html
Erişim tarihi: 08.02.2004

Geliş tarihi: 28.02.2006 / Kabul tarihi: 22.03.2006

Address for correspondence
M. Ziyet Yıldırım
Ankara Üniversitesi
Veteriner Fakültesi
Patoloji Anabilim Dalı,
06110 Dışkapı, Ankara.
e-mail: zyildir@veterinary.ankara.edu.tr